

Open Medicine Journal



Content list available at: www.benthamopen.com/MEDJ/

DOI: 10.2174/1874220301805010062, 2018, 5, 62-75



REVIEW ARTICLE

Nipple Reconstruction Techniques: Which is the Best Choice?

Nicolò Bertozzi^{1,*}, Francesco Simonacci¹, Marianna Pesce², PierLuigi Santi² and Edoardo Raposio¹

¹Department of Medicine and Surgery, Plastic Surgery Division, University of Parma; Cutaneous, Mini- invasive, Regenerative and Plastic Surgery Unit, Parma University Hospital, Parma, Italy

Received: May 7, 2018 Revised: September 6, 2018 Accepted: September 19, 2018

Abstract: Nipple-Areolar Complex (NAC) reconstruction represents the final, concluding journey of breast reconstruction by being able to give to reconstructed breasts the shape of a natural breast mound. Nevertheless an enormous amount of nipple reconstruction techniques are described in literature, given the fact that most reconstructive options fail to give satisfactory outcomes in relation to the long-term nipple projection. In this review, the authors will browse most common nipple reconstruction techniques, taking into account: Indication, outcome, and side effect. Composite nipple grafts, traditional flaps, flaps with autologous graft augmentation, flaps with allograft augmentation, and flaps with alloplastic augmentation are the main strategies employed nowadays. Composite nipple grafts give the best guarantee of color-texture match with the contralateral side and show satisfactory nipple projection even at long-term follow-up. Skate, star, C-V, and arrow flap are by far the most commonly employed and the most reliable local flaps, however loss of projection of up to 70 percent are reported in literature. Alloplastic grafts were associated with the lowest rates of projection loss followed by autologous and allogenic ones. Nevertheless allogenic grafts are also associated with the highest complication rate, while autologous and allogenic ones have similar rates. Infection, seroma, and fat necrosis are the more commonly reported complications of autologous grafting along with donor site morbidity, while allogenic and alloplastic augmentation grafts may also experience the risk of overcorrection and graft exposure. Given the numerous techniques described in literature it is clear that the ideal nipple reconstruction hasn't been found yet. Whereas it should be chosen on case to case basis depending on type of mastectomy, radiotherapy, type of reconstruction, skin thickness, tissue condition, and patients' expectations to ensure the best cosmetic outcome.

Keywords: Nipple-areola complex reconstruction, Breast cancer, Breast reconstruction, Plastic Surgery, Surgical techniques, Alloplastic grafts, Allogenic grafts.

1. INTRODUCTION

Nipple-Areolar Complex (NAC) reconstruction represents the final, concluding journey of breast reconstruction [1]. Despite being the less technically challenging step of breast reconstruction, it is of great concern for patients from an aesthetic and psychological point of view [2]. Indeed recreated NAC can finally give to reconstructed breasts the shape of a natural breast mound. Furthermore NAC reconstruction can be done anytime and following any type of breast reconstruction strategy.

Nevertheless an enormous amount of nipple reconstruction techniques and approach can be found in literature, given the fact that most reconstructive options fail to give satisfactory outcomes in relation to the long-term nipple projection [3].

2. MATERIALS AND METHODS

In this review, the authors will browse most common nipple reconstruction techniques, taking into account:

²Department of Surgery and Related Methodologies, Plastic Surgery Section, San Martino-IST University of Genova, Genova, Italy

^{*} Address correspondence to this author at the Department of Medicine and Surgery, Plastic Surgery Division, University of Parma; Cutaneous, Mininvasive, Regenerative and Plastic Surgery Unit, Parma University Hospital, Parma, Italy, Tel: +393342439587; E-mail: nicolo.bertozzi@yahoo.com

indication, outcome, and side effect. Notes of surgical technique won't be taken into consideration since it goes beyond the aim of this paper and are described in deep in numerous papers and books chapters.

A literature search was conducted across PubMed database from inception to March 2018 in order to identify a list of article of potential interest. Among those identified, manual review of titles, abstract and main text was conducted sequentially to capture relevant articles to be added to our paper. The keywords used for the search in the database were: "nipple," AND "reconstruction," OR "augmentation," OR "areola," OR "breast reconstruction," OR "graft," OR "allogeneic," OR "autologous," OR "synthetic".

Prospective, retrospective studies, and systematic reviews were included only if reporting outcomes of either nipple or NAC reconstruction following mastectomies. Each articles had to report nipple reconstruction outcomes and follow-up periods in order to be included. Whereas studies only describing surgical techniques or reviews with patient cohorts of articles already included in this review were excluded Chart. (1).

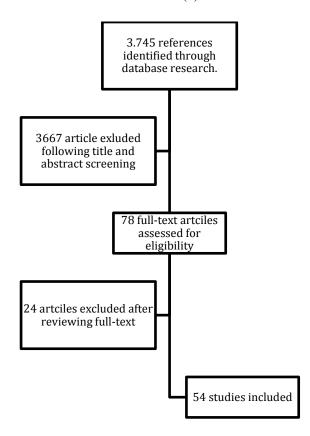

Chart. (1). Study's flowchart schematically reporting articles inclusion and exclusion criteria.

3. RESULTS

3.1. Anatomical Landmark

When recreating a normal breast mound, correct anatomical landmarks should be clearly kept in mind. Ideally, the nipple should be located at the point of maximum projection on the breast mound as it can be seen in a youthful breast, having a sternal notch-nipple distance ranging from 19 to 21 cm and a nipple to inframmammary fold distance ranging from 7 to 8 cm [3].

Furthermore nipples can differ even greatly from one person to another for what concerns: Size, shape, color, and position. Nevertheless nipples have an average 1.3 cm diameter, 0.9 cm high, and nipple-areola ratio of approximately 1:3 [4].

These measures can be particularly helpful in patients that underwent bilateral breast reconstructions, while the contralateral side guides the reconstructive strategy in monolateral ones.

3.2. Timing

Adjuvant therapies and revisional reconstructive procedures (including contralateral matching surgeries) guide timing of NAC reconstruction, which should be ideally done after a 3-5 months period following the last reconstructive procedure in order to let inflammation and edema fade [3]. Furthermore the breast mound would appear in his final shape having reached the desired grade of ptosis after this time break [5].

3.3. Patient Selection

Based on the reconstructive strategy, proper nipple reconstruction technique should be employed. Indeed prosthetic-based reconstructions tend to have thin skin as a consequence of skin expansion, while autologous reconstructions have skin paddle of various shape and varying skin thickness depending on the flap used [3]. Furthermore when present, contralateral NAC characteristics have to be taken into consideration when planning adequate matching reconstruction approach.

3.4. Nipple Reconstruction Techniques

Among the many ways to recreate a nipple, reconstructive strategies can be dived into the following categories: composite nipple grafts, traditional flaps, flaps with autologous graft augmentation, flaps with allograft augmentation, and flaps with alloplastic augmentation.

4. COMPOSITE NIPPLE GRAFTS

Special consideration should be given to composite nipple grafts. Distant site composite grafts were employed successfully. Toe pulp, and labial tissue grafts gave satisfactory results; however donor site morbidity made these techniques fall in disuse [6, 7]. Only contralateral nipple grafts still be even nowadays a widespread technique when patients have a contralateral over projected nipple [8]. Indeed nipples exceeding 1 cm in high can be safely removed of their distal portion to be used as free composite graft for contralateral nipple reconstruction with aesthetically pleasant outcomes. Nevertheless contralateral surgery, additional morbidity, reduced contralateral nipple sensation, and related addition emotional/psychological distress make patients incline to different reconstructive options [8]. Contralateral composite nipple graft is a feasible option even in irradiated breasts, and graft survival is likely to occur if proper medications are performed in the postoperative days [9]. Nipple grafts usually have an early postoperative discoloration; however altered pigmentation and hypertrophic scarring are usually not observed. Indeed composite nipple grafts give the best guarantee of color-texture match with the contralateral side and show satisfactory nipple projection even at long-term follow-up [10 - 12] (Table 1).

Table 1. Study's flowchart schematically reporting articles inclusion and exclusion criteria.

Authors	N° patients	Donor s	Recons	tructed nipple	Overall satisfactory rate	Failure	
		Normal sensation	Normal contractility	Sensation	Erectile function		
Zenn et al. [9]	57	47%	87%	35%	42%	96%	N/A
Spear et al. [10]	59	37%	27%	N/A	N/A	92%	3.4%
Lee et al. [11]	35	75.9%	72.4%	N/A	N/A	51.7%	0%

5. TRADITIONAL FLAPS

Over the last 30 years numerous local flaps along with their modifications were designed for nipple reconstruction; all of them owe their design to the Little's skate flap and Anton's arrow flap [13 - 35]. The development of a high amount of flaps described in literature can be explained the lack of the currently available techniques to provide reliably and predictably projection to the reconstructed nipples over time. Indeed 25 to 50% projection are lost on average due to scar contraction, thus reconstructed nipples should be initially overprojected in order to obtain satisfying cosmetic outcomes [35].

Two are the main causes of loss of projection: retraction forces and tissue contraction. Retraction forces exerted by surrounding and underlying tissues in order to return to their original position have to ability to reduce projection [35]. Furthermore centrally-based flaps are more subjection to retraction forces than subdermal-based ones. Contraction or shrinkage of reconstructed nipples occurs as a consequence of scar contraction and compromised blood supply at various and unpredictable degree.

Among the various flaps designed, C-V, S, star, skate, and arrow flaps are by far the most commonly employed [2].

Skate flap is one of the most appreciated flaps since it can reliably recreate a projected nipple over time [3]. It's a centrally-based flap that includes subdermal fat to guarantee long-term nipple projection. In its original design it leaves a doughnut-shaped area that needs to be grafted recreating the areala at the same time of nipple reconstruction. Modifications allowed for direct closure, nevertheless tapered flap design increases tension and retraction forces and tend to flatten reconstructed breasts.

Shestak [15] compared long-term results of reconstructed nipples with bell, skate, and star flaps and have found out that: (1) major loss of projection occurs during the first 3 post-operative months, while results tend to stabilize after the first six; (2) bell flap gives the worse results over time, while skate and arrow flaps can achieve the best outcomes; (3) skate flap is the most appropriate choice when projection goal is >5 mm. Richer *et al.* [16] also describes skate flap as the best reconstructive choice. Zhong *et al.* [17] described the high series of reconstruction (422 patients) with the skate flap, and reported a mean projection of 2.5 mm at 44 months of follow-up. Furthermore they reported that minor complication occurred in 7.22% of reconstructions: skin graft donor site dehiscence was the most common (3.1%) followed by partial graft non-take (2.1%).

Star flap has similar design to skate flap, nevertheless it allows for direct closure not requiring skin graft, thus reducing donor-site morbidity [18]. Opposing to skate flap, direct closure do not flatten reconstructed breast, furthermore the result scar is linear and can lie on the one resulting from skin sparing mastectomy. However it is reported to have lower nipple projection retention at long-term follow-up [19]. Banducci *et al.* [20] reported that star flap retain higher long-term projection when performed on autologous reconstructions, while Few *et al.* [21] reported no differences between autologous and implant-based ones. Furthermore they reported that wings lengths predictably correlate with initial and long-term projection.

C-V flap fuses skate and star flap designed into a pedicle-based flap that is easy to elevate and ensure direct closure of donor site [15, 22 - 24]. When employed for nipple reconstruction in implant-based breast reconstructions, higher amount of vascularized tissue should be included in the core of the flap to compensate for the dermal thinning caused by tissue-expansion stage (Fig. 1).

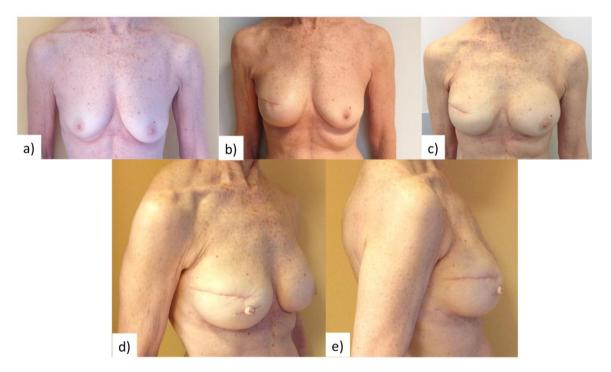

Fig. (1). A 43-year-old female patient who had undergone skin sparing mastectomy and expander-implant based right breast reconstruction. **(a,b)** Follow-up two months after contralateral symmetrization surgery of the left breast. **(c)** Frontal and lateral view of reconstructed nipple by means of at the 1st post-operative months **(d,e)**.

Arrow flap is a versatile flap characterized by geometric design, ease of dissection, and fast learning curve [25, 26]. It allows for direct closure but it adds a further vertical scar that can be covered by tattooing of the areola. Rubino *et al.*

[26] reported a better projection retention of their modification of the arrow flap when compared to the modified star flap. Furthermore no outcome difference was reported between autologous and implant-based breast reconstructions, with good patients satisfaction and compliance.

Bell, double opposing peri-areolar/purse-string, and top-hat flaps have different design than the previous ones since they are defined as pull-out/purse-string flaps [15, 26 - 29]. These flaps mobilize surrounding tissue through purse-string techniques in order to recreate a projected nipple; however a supple breast mound is required to perform these flaps.

As previously reported, Shestak [15] found that bell flap is not able to provide over time highly projected nipples, hence it should be performed only in case of contralateral nipple that has a projection of 2-3 mm.

Double opposing peri-areolar/purse-string flap is a good option in case of autologous-based reconstructed breasts that have large skin paddles and thick dermal/subcutaneous layers [27, 28].

Top-hat flap has peculiar design given the fact that no true flap is lifted, and purse-string sutures are used to give projection to the reconstructed nipple [29]. It is a centrally-based flap with broad base, thus high retraction forces are exerted preventing it from being able to achieve projected nipples over time.

Finally, S, double-opposing tab, and spiral flaps are the best choice when blood supply is an issue [18, 30 - 33]. Indeed, low blood supply is not only responsible for promoting scar tissue formation hence reconstructed nipple retraction, but also can led to partial or total flap loss.

S flap is a double-opposing flap oriented in a S-configuration, ideated by Cronin [33] in case of transversely located mastectomy scars. In the modification of Lossing *et al.* [30] no skin grafts were required for donor-site closure and 1 cm back-cuts were added to ease flap rotation, however the risk for tip necrosis increased greatly. Furthermore 80% projection was lost at 36 month of follow-up.

Double-opposing tab flap is also designed as double-opposing flaps placed on either side of mastectomy scars that transverse ideal nipple position. In the works of Kroll [18, 32] double-opposing tab flap proved itself to be a better choice than S flap by being able to provide satisfying projection over long-term follow-up.

Spiral flap is characterized by simple design and ease of elevation. It employs only little amount of breast skin since it is designed over the mastectomy scar. However including scar tissue within the flap can result in reduced blood supply and limited projection over long-term follow-up [34] (Table 2).

Table 2. Studies reporting outcomes following composite nipple grafts.

Flap	Authors	N° Patients	Projection (mm)	Follow-up (months)	Final projection (mm)	Projection loss (%)	Satisfaction rate (%)
	Shestack et al. [15]	23	N/A	12	N/A	40.94	N/A
Skate flap	Richter et al. [16]	29	N/A	9	9.24	45	N/A
	Zhong <i>et al</i> . [17]	422	N/A	44	2.5	N/A	N/A
	Shestak et al. [15]	28	N/A	12	NA	43.36	N/A
	Banducci et al. [20]	28	N/A	38	NA	71.3	N/A
Star flap	Few <i>et al.</i> [21]	93	10-21	12	4-8.3	59	N/A
_	Kroll et al.[18]	47	N/A	24	1.97	N/A	N/A
	Rubino et al.[26]	16	N/A	12	3.25	66.7	N/A
	Losken et al.[22]	11	N/A	60	3.77	N/A	81%
C-V flap	Valdatta et al. [23]	29	N/A	12	3.52	32	N/A
•	El-Ali et al. [24]	50	N/A	15	2.17	45	72%
Α σ	Li et al.[25]	N/A	N/A	3	NA	50	N/A
Arrow flap	Rubino et al.[26]	16	N/A	12	4.75	50.9	N/A
Bell flap	Shestak et al.[15]	17	N/A	12	NA	73.95	N/A
D : 1/ /	Dolmans et al.[27]	14	N/A	12	5	50	82
Peri-areola/purse-string flap	Shestak et al.[28]	47	N/A	12	N/A	N/A	N/A
Top-hat flap	Gamboa-Bobadilla[29]	23	N/A	18	6	N/A	90
C C	Cheng <i>et al.</i> [30]	N/A	N/A	18	3.27	NA	86.4
S-flap	Lossing et al. [31]	21	N/A	36	3.9	80	82
D 11 : 41 d	Kroll <i>et al</i> . [18]	106	N/A	24	2.43	NA	N/A
Double-opposing tab flap	Kroll & Hamilton [32]	50	11.1	>10	3.8	66	N/A

6. AUTOLOGOUS GRAFT WITH TRADITIONAL FLAPS

In the attempt to provide long-term maintenance of projection to reconstructed nipples, autologous, allogenic, and alloplastic grafts were incorporated in the architecture of traditional flaps [7, 36 - 58].

Among the various autologous grafts available, costal cartilage is one of the most valuable, particularly when performing free flap breast reconstructions where a little portion of costal cartilage is removed during dissection of the internal mammary vessels and can be banked for the time of nipple reconstruction [36 - 40]. Thus costal cartilage harvest has minimal donor site morbidity and authors reported sustained nipple projection. However costal cartilage graft are discouraged in case of breasts reconstructed by means of thick and stiff skin flap as the SGAP flap because of the unsatisfying results [39]. Furthermore costal cartilage guarantees superior nipple projection maintenance over time when compared to the other autologous grafts employed, however the excessive rigidity of reconstructed nipples can be an issue for patients. Finally complications as partial flap loss, nipple malposition, and cartilage exposure may occur in as high as 12% of reconstructions [39].

Auricular cartilage was also advocated as augmentation graft for nipple reconstruction [41, 42]. Results showed higher loss in projection when compared to costal cartilage grafts, with minimal but still higher donor site morbidity, and low complication rate.

Fat graft has been also proposed for reconstructed nipple augmentation. Bernard [43] advocates for fat grafting the site where nipple is going to be recreated prior to C-V flap elevation, especially in breast that underwent tissue expansion. While Eo *et al.* [44] grafted dermal fat harvested from discarded breast tissue at the center of a C-V flap. Fat graft is easy, fast, with minimal donor site morbidity, and they found satisfactory long-term nipple projection. However high reabsorption rate and projection loss are reported in radiated breasts.

Finally, Chia *et al.* [45] advocated for the use of stacked dermal grafts harvest from the dog-ear deformities of previous scars in conjunction with C-V flap. Reabsorption rate ranged from 25% to 30% and initial overcorrection should be performed. They found out that nipples reconstructed with thicker dermis of Latissimus Dorsi skin island were less prone to contracture. Furthermore patietns that underwent adjuvant radiotherapy had poorer results and higher complications (Table 3).

Autologous Grafts	Local flap	Authors	Grafts size	N° Patients	Projection (mm)	Follow-up (months)	Final projection (mm)	Projection loss (%)	Satisfaction rate (%)
Costal cartilage graft	Arrow flap Modified top hat C-V flap	Guerra et al. [36] Heitland et al. [37] Cheng et al. [38, 39] Mori et al. [40]	10 x 10 x 15 mm N/A 10 x 10 x 10 mm	454 17 58 8	N/A N/A 11.1 N/A	84 12 45 12.6	N/A N/A 8.2 N/A	N/A 25 26.1 41	N/A 76.5 N/A N/A
Auricular cartilage graft	C-V flap Bilobed Trilobed flap	Jones & Erdman [41] Tanabe <i>et al</i> . [42]	N/A N/A N/A	23 8 6	10 N/A N/A	24 21.3 31.6	3.3 7,4 3.1	67 5.4 61	57 N/A N/A
Fat graft	C-V flap	Bernard & Beran [43] Eo <i>et al.</i> [44]	1-2 cc 1x1x2 cm	13 20	N/A 12-18	12 12	N/A 6-12	N/A 25-50	N/A N/A
Darmal araft	C V flor	Cl.:41 [45]	NT/A	40	11.5	1.2	0	20	NT/A

Table 3. Studies reporting outcomes of nipple reconstructions by means of traditional flaps.

7. ALLOPLASTIC GRAFT AUGMENTATION

Alloplastic grafts were investigated in place of autologous one for nipple reconstruction in order to reduce morbidity related to donor sites. Alloplastic augmentation grafts proved to be able to retain long-term nipple projection in various studies [7, 46 - 50]. Hallock [46] in 1990 was the first to describe alloplastic grafts augmentation for nipple projection. He inserted polyurethane-coated silicon gel implants in subdermal pockets in two patients that underwent autologous-based breast reconstruction. No loss of projection was observed at long-term follow-up.

Evans *et al.* [47] described the use of calcium hydroxylapatite gel (Radiesse; BioForm, Inc., Franksville, WI, USA) for secondary nipple reconstructions. Patient satisfaction at 10 months follow-up was the only parameter assessed, and no postoperative complications were reported.

Panettiere *et al.* [7] described the use of labia minora wedge and composite nipple graft in conjunction to hydroxyethyl methacrylate and ethyl methacrylate hyaluronic acid suspension (DermaLive marketed through Dermatech, Paris, France) injections performed at the 2nd postoperative months. Good long-term nipple projection, high patient satisfaction rate and no complications were reported. However outcomes were significantly better when patients underwent nipple reconstruction with labia minora wedge and hydroxyethyl methacrylate and ethyl methacrylate hyaluronic acid suspension injections. Furthermore one patient had false-positive result on PET scan.

Yanaga [48] employed artificial bone (Ceratite; Chugai Medical Device, Tokyo, Japan) as augmentation graft in nipple reconstruction positioned in the core of elevated traditional flaps. No loss of nipple projection was reported at long-term follow-up in all patients treated.

Wong *et al.* [49] reported the use of polytetrafluoroethylene in nipple reconstruction. Overall patient satisfaction rate was high and good nipple projection was retained. Implant extrusion was reported in one case only that required removal and replacement.

Jankau *et al.* [50] perfromed 30 nipple reconstruction by means of C-V flap along with a silicone rod (NA 515-7, Nagosil; Nagor Ltd., Isle of Man, United Kingdom) for augmentation. All patients that underwent breast reconstruction by means of latissimus dorsi flap developed nipple necrosis, implant exposure and healed by secondary intention. While the remaining patients that had undergone breast reconstruction by means of TRAM flap had no complications and experienced a 33.9% decrease in nipple projection at 10-month follow-up (Table 4).

Alloplastic Implants	Authors	N° Patients	Grafts size	Projection (mm)	Follow-up (months)	Final projection (mm)	Projection loss (%)	Satisfaction rate (%)
Polyurethane-coated silicone gel implant	Hallock [46]	2	N/A	N/A	N/A	N/A	0	N/A
Injectable calcium hydroxyapatite embedded in a cellulose gel	Evans <i>et al.</i> [47]	6	0.4-1.0 mL	N/A	6	N/A	N/A	100%
Hyaluronic acid + labia minora Hyaluronic acid + nipple sharing	Panettiere <i>et al</i> . [7]	70 20	0.2 mL 0.2 mL	6.6 6.2	12 12	5.6 3.5	15.2 43.5	N/A N/A
Artificial bone	Yanaga [48]	100	N/A	N/A	N/A	N/A	19.5	N/A
Polytetrafluoroethylene	Wong <i>et al.</i> [49]	17	3.5 mm	N/A	N/A	4-5	N/A	88
Silicone + C-V flap	Jankau <i>et al</i> .	30	N/A	16.73	10	11.2	33.9	N/A

Table 4. Studies reporting outcomes of nipple reconstructions by means of autologous grafts and traditional flaps.

8. ALLOGENIC GRAFT AUGMENTATION

Acellular Dermal Matrix (ADM) not only revolutionized the field of implant-based breast reconstruction but also that of nipple reconstruction [51 - 55]. Indeed ADMs were shaped differently by various authors and employed as augmentation graft in combination with traditional flap to create sustained projected nipple. ADMs were attractive given their low reabsorption rate with high incorporation rate that helped reduce the risk of infections. ADMs were particularly suited for revisional nipple reconstruction as they can ensure low to mild projection loss at long-term follow-up [3]. Furthermore, given the high cost of ADMs, they can be banked at the time of breast reconstruction in order to cut down related costs [52]. AlloDerm (LifeCell Corporation, Branchburg, NJ, USA) and SurgiMend (TEI Biosciences, Boston, MA, USA) were the ADMs employed by Nahabedian [51], Chen *et al.* [52], Garramone and Lam [53], Seaman *et al.* [54], Bramhall *et al.* [55], and Craft and May [56].

Across all studies, nipple projection loss rate was similar, ranging from 48.8% to 53%; only Craft and May [56] reported loss of nipple projection as low as 25%. Nevertheless, overall complication rate was lower than alloplastic and autologous graft too.

Other allogenic material employed as augmentation grafts for nipple reconstruction were: lyophilized Costal

Cartilage and extracellular matrix collagen [57, 58].

Kim and Lee [57] described the use of cadaveric lyophilized costal cartilage along with modified top hat technique. However they observed 57.7% loss of projection at 12 months follow-up, concluding that no added benefit could be achieved when compared with traditional flap only.

Tierney *et al.* [58] used extracellular matrix collagen of porcine small intestinal submucosa origin (Biodesign Nipple Reconstruction Cylinder; Cook, Inc., Bloomington, IN, USA) shaped into rolled cylinder as augmentation graft along with skate flap for nipple reconstruction. At 6 months, loss of projection ranged from 30 to 50%, and reconstructed nipples were 3 to 5 mm high. Furthermore the only reported complication was cylinder extrusion that occurred in 3.5% of reconstructed nipples requiring revision surgery (Table 5).

Table 5. Studies reporting outcomes of nipple reconstructions by means of alloplastic implants and traditional flaps.

Allograft employed + local flap	Authors	N° Patients	Grafts size	Projection (mm)	Follow-up (months)	Final projection (mm)	Projection loss (%)	Satisfaction rate (%)
AlloDerm + C-V flap	Nahabedian <i>et al.</i> [51] Chen <i>et al.</i> [52]	8 11	1 x 2 cm N/A	7-8 NA/A	6-12 7	4-5 N/A	50% N/A	N/A N/A
AlloDerm + star flap	Garramone &	14 with implant- based reconstruction	1.5 x 4.5 cm	1.2	12	0.7	53	N/A
Anobemi + star nap	Lam ⁵³	16 following TRAM-based reconstruction	1.5 x 4.5 cm	1.15	12	0.5	48.8	N/A
AlloDerm + skate flap	Seaman et al. [54]	12	N/A	N/A	N/A	N/A	N/A	N/A
SurgiMend + arrow flap	Bramhall <i>et al.</i> [55]	13	3 x 1 cm + 1 x 1 cm	10.7	12	5.2	51.4	N/A
SurgiMend + skate flap	Craft & May [56]	N/A	50 x 50 x 0.2 mm	8	7	6	25	N/A
Lyophilized costal cartilage + modified top hat flap	Kim & Lee [57]	17	N/A	N/A	12	N/A	57.7	N/A
Extracellular matrix collagen + skate flap	Tierney et al. [58]	83	0.7-1 x 1-1.5 cm	6-7	6	3-5	30-50	N/A

9. DISCUSSION

Most NAC reconstruction follow its loss as consequence of breast cancer, but it can be also caused by trauma, congenital absence, burn deformities, and complications from breast surgeries [1]. In case of breast cancer, many surgical techniques and devices have been developed for breast reconstruction to restore an aesthetically pleasing breast shape, however patients may still experience psychological distress until NAC recreation [59 - 91]. Thus, NAC reconstruction is often the final and completing stage of breast reconstruction for postmastectomy patients [2]. During the last 30 years an enormous amount of techniques has been described given the unsatisfactory results obtained [3]. Indeed, the ideal reconstructed nipple should symmetrically resemble the contralateral one in high and diameter and should match in color and texture. Contralateral color/texture match can be achieved by tattooing, but nipple reconstruction options fail to ensure adequate nipple projection at long-term follow-up [3]. Composite nipple grafts give the best guarantee of color-texture match with the contralateral side and show satisfactory nipple projection even at long-term follow-up [11, 12]. Moreover composite nipple graft is the better choice in case of breast that has undergone implanted-based reconstruction where reconstructed breast skin envelope is usually tight and thin. Indeed, local flaps would be more prone to shrinkage because of tension [11, 12].

Local flaps most commonly used have a loss of projection of up to 70 percent. This is particularly true when reconstruction is under-taken in the thinned dermis seen after tissue expansion or following adjuvant radiotherapy. Nevertheless they give the best outcomes in case of reconstructed breast by means of *Latissimus Dorsi* flap, followed by gluteal one. Indeed these are the flap that display the thickest dermis layer. Whereas autologous reconstruction with flap raised from the abdominal wall or *gracilis* flap are more prone to nipple projection loss because of the thinner dermis [2, 3, 30].

Skate, star, C-V, and arrow flap are by far the most commonly employed and the most reliable ones; hence surgeons should be familiar with them and be able to employ the most adequate one on case-to-case basis [10]. Minor morbidity is usually associated, while the main complication is tip necrosis of elevated flaps.

Autologous, allogenic, and alloplastic materials proved to be able to provide sustained projection to reconstructed nipples [12]. Alloplastic grafts were associated with the lowest rates of projection loss followed by autologous and allogenic ones. Nevertheless allogenic grafts are also associated with the highest complication rate, while autologous and allogenic ones have similar rates. Infection, seroma, and fat necrosis are the more commonly reported complications of autologous grafting along with donor site morbidity, while allogenic and alloplastic augmentation grafts may also experience the risk of overcorrection and graft exposure [12].

CONCLUSION

NAC reconstruction is the final and concluding stage of breast reconstruction. Given the numerous techniques described in literature it is clear that the ideal nipple reconstruction hasn't been found yet. Indeed current techniques are unable to ensure symmetry with the contralateral nipple in high and diameter and color/texture match. However, surgeons should be familiar with most nipple reconstruction techniques since one can be the best choice over another depending on type of mastectomy, radiotherapy, type of reconstruction, skin thickness, tissue condition, and patients' expectations. Skate, star, arrow, and C-V flap are usually surgeons' first choice given long-term outcomes. Common traditional flaps can be employed along or in combination of augmentation grafts. Autologous grafts ensure sustained nipple projection but donor site morbidity remains an issue as well as implant extrusion in case of alloplastic grafts. In addition, careful patient evaluation and trustful doctor-patient relationship are essential to achieve satisfying results.

CONSENT FOR PUBLICATION

Not applicable.

CONFLICT OF INTEREST

There is no conflict of interest, financial or otherwise.

ACKNOWLEDGEMENTS

Declared none.

REFERENCES

- [1] Nimboriboonporn A, Chuthapisith S. Nipple-areola complex reconstruction. Gland Surg 2014; 3(1): 35-42. [PMID: 25083492]
- [2] Satteson ES, Brown BJ, Nahabedian MY. Nipple-areolar complex reconstruction and patient satisfaction: A systematic review and meta-analysis. Gland Surg 2017; 6(1): 4-13. [http://dx.doi.org/10.21037/gs.2016.08.01] [PMID: 28210547]
- [3] Patel KM, Nahabedian MY. Reconstruction of the nipple-areola complex. Plastic Surgery. 3rd ed. New York: Elsevier Ltd. 2013; pp. 498-520.
- [4] Sanuki J, Fukuma E, Uchida Y. Morphologic study of nipple-areola complex in 600 breasts. Aesthetic Plast Surg 2009; 33(3): 295-7. [http://dx.doi.org/10.1007/s00266-008-9194-y] [PMID: 18626683]
- [5] Nahabedian MY. Nipple reconstruction. Clin Plast Surg 2007; 34(1): 131-7. [abstract vii.]. [http://dx.doi.org/10.1016/j.cps.2006.11.009] [PMID: 17307077]
- [6] Amarante JT, Santa-Comba A, Reis J, Malheiro E. Halux pulp composite graft in nipple reconstruction. Aesthetic Plast Surg 1994; 18(3): 299-300.
 [http://dx.doi.org/10.1007/BF00449798] [PMID: 7976765]
- [7] Panettiere P, Marchetti L, Accorsi D. Filler injection enhances the projection of the reconstructed nipple: An original easy technique. Aesthetic Plast Surg 2005; 29(4): 287-94. [http://dx.doi.org/10.1007/s00266-004-0145-y] [PMID: 16044237]
- [8] Bhatty MA, Berry RB. Nipple-areola reconstruction by tattooing and nipple sharing. Br J Plast Surg 1997; 50(5): 331-4. [http://dx.doi.org/10.1016/S0007-1226(97)90541-5] [PMID: 9245866]

- Zenn MR, Garofalo JA. Unilateral nipple reconstruction with nipple sharing: Time for a second look. Plast Reconstr Surg 2009; 123(6): 1648-53.
 [http://dx.doi.org/10.1097/PRS.0b013e3181a3f2f9] [PMID: 19483562]
- [10] Spear SL, Schaffner AD, Jespersen MR, Goldstein JA. Donor-site morbidity and patient satisfaction using a composite nipple graft for unilateral nipple reconstruction in the radiated and non-radiated breast. Plast Reconstr Surg 2011; 127: 1-10. [http://dx.doi.org/10.1097/PRS.0b013e318208d107] [PMID: 20871489]
- [11] Lee TJ, Noh HJ, Kim EK, Eom JS. Reducing donor site morbidity when reconstructing the nipple using a composite nipple graft. Arch Plast Surg 2012; 39(4): 384-9.

 [http://dx.doi.org/10.5999/aps.2012.39.4.384] [PMID: 22872843]
- [12] Winocour S, Saksena A, Oh C, et al. A Systematic review of comparison of autologous, allogeneic, and synthetic augmentation grafts in nipple reconstruction. Plast Reconstr Surg 2016; 137(1): 14e-23e.
 [http://dx.doi.org/10.1097/PRS.0000000000001861] [PMID: 26710046]
- [13] Little JW III. Nipple-areola reconstruction. Clin Plast Surg 1984; 11(2): 351-64.
 [PMID: 6373095]
- [14] Anton MA, Eskenazi LB, Hartrampf CR Jr. Nipple reconstruction with local flaps: Star and wrap flaps. Perspect Plast Surg 1991; 5: 67-78.
- [15] Shestak KC, Gabriel A, Landecker A, Peters S, Shestak A, Kim J. Assessment of long-term nipple projection: A comparison of three techniques. Plast Reconstr Surg 2002; 110(3): 780-6. [http://dx.doi.org/10.1097/00006534-200209010-00010] [PMID: 12172139]
- [16] Richter DF, Reichenberger MA, Faymonville C. Comparison of the nipple projection after reconstruction with three different methods. Handchir Mikrochir Plast Chir 2004; 36(6): 374-8.

 [http://dx.doi.org/10.1055/s-2004-821031] [PMID: 15633081]
- [17] Zhong T, Antony A, Cordeiro P. Surgical outcomes and nipple projection using the modified skate flap for nipple-areolar reconstruction in a series of 422 implant reconstructions. Ann Plast Surg 2009; 62(5): 591-5.
 [http://dx.doi.org/10.1097/SAP.0b013e31819fb1c9] [PMID: 19387168]
- [18] Kroll SS, Reece GP, Miller MJ, et al. Comparison of nipple projection with the modified double-opposing tab and star flaps. Plast Reconstr Surg 1997; 99(6): 1602-5.
 [http://dx.doi.org/10.1097/00006534-199705010-00020] [PMID: 9145129]
- [19] Alfano C, Tenna S, Caggiati A, Campanella A. Nipple reconstruction by local flaps: A long-term comparative study between star and skate techniques. Acta Chir Plast 2004; 46(4): 127-31.
 [PMID: 15715145]
- [20] Banducci DR, Le TK, Hughes KC. Long-term follow-up of a modified Anton-Hartrampf nipple reconstruction. Ann Plast Surg 1999; 43(5): 467-9.
 [http://dx.doi.org/10.1097/00000637-199911000-00001] [PMID: 10560860]
- [21] Few JW, Marcus JR, Casas LA, Aitken ME, Redding J. Long-term predictable nipple projection following reconstruction. Plast Reconstr Surg 1999; 104(5): 1321-4.
 [http://dx.doi.org/10.1097/00006534-199910000-00012] [PMID: 10513912]
- [22] Losken A, Mackay GJ, Bostwick J III. Nipple reconstruction using the C-V flap technique: A long-term evaluation. Plast Reconstr Surg 2001; 108(2): 361-9.
 [http://dx.doi.org/10.1097/00006534-200108000-00013] [PMID: 11496176]
- [23] Valdatta L, Montemurro P, Tamborini F, Fidanza C, Gottardi A, Scamoni S. Our experience of nipple reconstruction using the C-V flap technique: 1 year evaluation. J Plast Reconstr Aesthet Surg 2009; 62(10): 1293-8. [http://dx.doi.org/10.1016/j.bjps.2008.03.064] [PMID: 18691957]
- [24] El-Ali K, Dalal M, Kat CC. Modified C-V flap for nipple reconstruction: Our results in 50 patients. J Plast Reconstr Aesthet Surg 2009; 62(8): 991-6.
 [http://dx.doi.org/10.1016/j.bjps.2007.12.059] [PMID: 18595790]
- [25] Li W, Mu LH, Luan J, et al. Nipple-areolar reconstruction with the modified arrow flap. Zhonghua Zheng Xing Wai Ke Za Zhi 2008; 24(1): 23-5.
 [PMID: 18437977]
- [26] Rubino C, Dessy LA, Posadinu A. A modified technique for nipple reconstruction: The 'arrow flap'. Br J Plast Surg 2003; 56(3): 247-51. [http://dx.doi.org/10.1016/S0007-1226(03)00094-8] [PMID: 12859920]
- [27] Dolmans GH, van de Kar AL, van Rappard JH, Hoogbergen MM. Nipple reconstruction: The "Hammond" flap. Plast Reconstr Surg 2008; 121(1): 353-4.
 [http://dx.doi.org/10.1097/01.prs.0000300297.72188.e4] [PMID: 18176266]
- [28] Shestak KC, Nguyen TD. The double opposing periareola flap: A novel concept for nipple-areola reconstruction. Plast Reconstr Surg 2007; 119(2): 473-80.
 [http://dx.doi.org/10.1097/01.prs.0000246382.40806.26] [PMID: 17230078]

- [29] Gamboa-Bobadilla GM. Nipple reconstruction: The top hat technique. Ann Plast Surg 2005; 54(3): 243-6.
 [PMID: 15725823]
- [30] Cheng MS, Ho CM, Cheung WY, Or A, Wong WM. Nipple-areola reconstruction in autologous breast reconstruction: Chinese patients' perspective. Ann Plast Surg 2004; 53(4): 328-33. [http://dx.doi.org/10.1097/01.sap.0000137247.53249.a1] [PMID: 15385765]
- [31] Lossing C, Brongo S, Holmström H. Nipple reconstruction with a modified S-flap technique. Scand J Plast Reconstr Surg Hand Surg 1998; 32(3): 275-9. [http://dx.doi.org/10.1080/02844319850158606] [PMID: 9785430]
- [32] Kroll SS, Hamilton S. Nipple reconstruction with the double-opposing-tab flap. Plast Reconstr Surg 1989; 84(3): 520-5. [http://dx.doi.org/10.1097/00006534-198909000-00026] [PMID: 2762412]
- [33] Cronin ED, Humphreys DH, Ruiz-Razura A. Nipple reconstruction: The S flap. Plast Reconstr Surg 1988; 81(5): 783-7. [http://dx.doi.org/10.1097/00006534-198805000-00026] [PMID: 3362992]
- [34] Di Benedetto G, Sperti V, Pierangeli M, Bertani A. A simple and reliable method of nipple reconstruction using a spiral flap made of residual scar tissue. Plast Reconstr Surg 2004; 114(1): 158-61.
 [http://dx.doi.org/10.1097/01.PRS.0000128378.13290.36] [PMID: 15220585]
- [35] Farhadi J, Maksvytyte GK, Schaefer DJ, Pierer G, Scheufler O. Reconstruction of the nipple-areola complex: An update. J Plast Reconstr Aesthet Surg 2006; 59(1): 40-53. [http://dx.doi.org/10.1016/j.bjps.2005.08.006] [PMID: 16482789]
- [36] Guerra AB, Khoobehi K, Metzinger SE, Allen RJ. New technique for nipple areola reconstruction: Arrow flap and rib cartilage graft for long-lasting nipple projection. Ann Plast Surg 2003; 50(1): 31-7. [http://dx.doi.org/10.1097/00000637-200301000-00006] [PMID: 12545106]
- [37] Heitland A, Markowicz M, Koellensperger E, Allen R, Pallua N. Long-term nipple shrinkage following augmentation by an autologous rib cartilage transplant in free DIEP-flaps. J Plast Reconstr Aesthet Surg 2006; 59(10): 1063-7.

 [http://dx.doi.org/10.1016/j.bjps.2005.02.021] [PMID: 16996429]
- [38] Cheng MH, Ho-Asjoe M, Wei FC, Chuang DC. Nipple reconstruction in asian females using banked cartilage graft and modified top hat flap. Br J Plast Surg 2003; 56(7): 692-4. [http://dx.doi.org/10.1016/S0007-1226(03)00205-4] [PMID: 12969669]
- [39] Cheng MH, Rodriguez ED, Smartt JM, Cardenas-Mejia A. Nipple reconstruction using the modified top hat flap with banked costal cartilage graft: Long-term follow-up in 58 patients. Ann Plast Surg 2007; 59(6): 621-8.
 [http://dx.doi.org/10.1097/SAP.0b013e318048573c] [PMID: 18046141]
- [40] Mori H, Uemura N, Okazaki M. Nipple reconstruction with banked costal cartilage after vertical-type skin-sparing mastectomy and deep inferior epigastric artery perforator ap. Breast Cancer 2015; 22: 85-97. [http://dx.doi.org/10.1007/s12282-011-0329-7]
- [41] Jones AP, Erdmann M. Projection and patient satisfaction using the "Hamburger" nipple reconstruction technique. J Plast Reconstr Aesthet Surg 2012; 65(2): 207-12. [http://dx.doi.org/10.1016/j.bjps.2011.09.014] [PMID: 21958990]
- [42] Tanabe HY, Tai Y, Kiyokawa K, Yamauchi T. Nipple-areola reconstruction with a dermal-fat flap and rolled auricular cartilage. Plast Reconstr Surg 1997; 100(2): 431-8.

 [http://dx.doi.org/10.1097/00006534-199708000-00025] [PMID: 9252612]
- [43] Bernard RW, Berna SJ. Autologous fat graft in nipple reconstruction. Plast Reconstr Surg 2003; 112(4): 964-8. [http://dx.doi.org/10.1097/01.PRS.0000076245.12249.BE] [PMID: 12973210]
- [44] Eo S, Kim SS, Da Lio AL. Nipple reconstruction with C-v flap using dermofat graft. Ann Plast Surg 2007; 58(2): 137-40. [http://dx.doi.org/10.1097/01.sap.0000235445.86570.80] [PMID: 17245138]
- [45] Chia HL, Wong M, Tan BK. Nipple reconstruction with rolled dermal graft support. Arch Plast Surg 2014; 41(2): 158-62. [http://dx.doi.org/10.5999/aps.2014.41.2.158] [PMID: 24665425]
- [46] Hallock GG. Polyurethane nipple prosthesis. Ann Plast Surg 1990; 24(1): 80-5. [http://dx.doi.org/10.1097/0000637-199001000-00015] [PMID: 2301890]
- [47] Evans KK, Rasko Y, Lenert J, Olding M. The use of calcium hydroxylapatite for nipple projection after failed nipple-areolar reconstruction: early results. Ann Plast Surg 2005; 55(1): 25-9. [http://dx.doi.org/10.1097/01.sap.0000168370.81333.97] [PMID: 15985787]
- [48] Yanaga H. Nipple-areola reconstruction with a dermal-fat flap: Technical improvement from rolled auricular cartilage to artificial bone. Plast Reconstr Surg 2003; 112(7): 1863-9.

 [http://dx.doi.org/10.1097/01.PRS.0000091243.42112.32] [PMID: 14663232]
- [49] Wong RK, Wichterman L, Parson SD. Skin sparing nipple reconstruction with polytetrafluoroethylene implant. Ann Plast Surg 2008; 61(3): 256-8.
 [http://dx.doi.org/10.1097/SAP.0b013e31815d5bfa] [PMID: 18724123]

- [50] Jankau J, Jaśkiewicz J, Ankiewicz A. A new method for using a silicone rod for permanent nipple projection after breast reconstruction procedures. Breast 2011; 20(2): 124-8. [http://dx.doi.org/10.1016/j.breast.2010.10.001] [PMID: 21115347]
- [51] Nahabedian MY. Secondary nipple reconstruction using local flaps and AlloDerm. Plast Reconstr Surg 2005; 115(7): 2056-61. [http://dx.doi.org/10.1097/01.PRS.0000164490.99581.F9] [PMID: 15923855]
- [52] Chen WF, Barounis D, Kalimuthu R. A novel cost-saving approach to the use of acellular dermal matrix (AlloDerm) in postmastectomy breast and nipple reconstructions. Plast Reconstr Surg 2010; 125(2): 479-81.
 [http://dx.doi.org/10.1097/PRS.0b013e3181c82da6] [PMID: 20124833]
- [53] Garramone CE, Lam B. Use of AlloDerm in primary nipple reconstruction to improve long-term nipple projection. Plast Reconstr Surg 2007; 119(6): 1663-8.
 [http://dx.doi.org/10.1097/01.prs.0000258831.38615.80] [PMID: 17440338]
- [54] Seaman BJ, Akbari SR, Davison SP. A novel technique for nipple-areola complex reconstruction: The acellular dermal matrix onlay graft. Plast Reconstr Surg 2012; 129(3): 580e-1e. [http://dx.doi.org/10.1097/PRS.0b013e3182419c68] [PMID: 22374028]
- [55] Bramhall RJ, Thiruchelvam PTR, Concepcion M, Gui GP. Use of Acellular Dermal Matrix (ADM) in nipple reconstruction: The 'central-pillar technique'. Gland Surg 2017; 6(4): 394-8.
 [http://dx.doi.org/10.21037/gs.2017.03.13] [PMID: 28861381]
- [56] Craft RO, May JW Jr. Staged nipple reconstruction with vascularized SurgiMend acellular dermal matrix. Plast Reconstr Surg 2011; 127(6): 148e-9e.
 [http://dx.doi.org/10.1097/PRS.0b013e3182131e74] [PMID: 21617431]
- [57] Kim EK, Lee TJ. Use of lyophilized allogeneic costal cartilage: Is it effective to maintain the projection of the reconstructed nipple? Ann Plast Surg 2011; 66(2): 128-30.
 [http://dx.doi.org/10.1097/SAP.0b013e3181ee73e8] [PMID: 21178755]
- [58] Tierney BP, Hodde JP, Changkuon DI. Biologic collagen cylinder with skate flap technique for nipple reconstruction. Plast Surg Int 2014; 2014: 194087.
 [http://dx.doi.org/10.1155/2014/194087] [PMID: 25114802]
- [59] Raposio E, Santi PL. Topical application of DMSO as an adjunct to tissue expansion for breast reconstruction. Br J Plast Surg 1999; 52(3): 194-7.
 [http://dx.doi.org/10.1054/bjps.1998.3096] [PMID: 10474470]
- [60] Raposio E, Bertozzi N. Quantitative difference of acute intraoperative expansion in various body regions. Eur Rev Med Pharmacol Sci 2017; 21(3): 454-9.
 [PMID: 28239827]
- [61] Raposio E, Bertozzi N. Ultrastructural effects of topical dimethyl sulfoxide on collage fibers during acute skin expansion in a human *ex-vivo* model. Eur J Plast Surg 2017; 40: 270-6.

 [http://dx.doi.org/10.1007/s00238-017-1301-3]
- [62] Galli A, Raposio E, Santi P. Reconstruction of full-thickness defects of the thoracic wall by myocutaneous flap transfer: Latissimus dorsi compared with transverse rectus abdominis. Scand J Plast Reconstr Surg Hand Surg 1995; 29(1): 39-43. [http://dx.doi.org/10.3109/02844319509048421] [PMID: 7597388]
- [63] Raposio E, Belgrano V, Santi P, Chiorri C. Which is the ideal breast size?: Some social clues for plastic surgeons. Ann Plast Surg 2016; 76(3): 340-5.
 [http://dx.doi.org/10.1097/SAP.000000000000471] [PMID: 25664414]
- [64] Raposio E, Cicchetti S, Adami M, Ciliberti RG, Santi PL. Computer planning for breast reconstruction by tissue expansion: An update. Plast Reconstr Surg 2004; 113(7): 2095-7. [http://dx.doi.org/10.1097/01.PRS.0000121189.51406.12] [PMID: 15253203]
- [65] Raposio E, Caregnato P, Barabino P, et al. [Computer-based preoperative planning for breast reconstruction in the woman with unilateral breast hypoplasia]. Minerva Chir 2002; 57(5): 711-4. [PMID: 12370677]
- [66] Fan J, Raposio E, Wang J, Nordström RE. Development of the inframammary fold and ptosis in breast reconstruction with textured tissue expanders. Aesthetic Plast Surg 2002; 26(3): 219-22. [http://dx.doi.org/10.1007/s00266-002-1477-0] [PMID: 12140704]
- [67] Porro I, Schenone A, Fato M, Raposio E, Molinari E, Beltrame F. An integrated environment for plastic surgery support: building virtual patients, simulating interventions, and supporting intraoperative decisions. Comput Med Imaging Graph 2005; 29(5): 385-94. [http://dx.doi.org/10.1016/j.compmedimag.2005.02.005] [PMID: 15893913]
- [68] Simonacci F, Bertozzi N, Grieco MP, Grignaffini E, Raposio E. Autologous fat transplantation for breast reconstruction: A literature review. Ann Med Surg (Lond) 2016; 12: 94-100. [http://dx.doi.org/10.1016/j.amsu.2016.11.012] [PMID: 27942383]
- [69] Raposio E, Caruana G, Petrella M, Bonomini S, Grieco MP. A standardized method of isolating adipose-derived stem cells for clinical

- applications. Ann Plast Surg 2016; 76(1): 124-6. [http://dx.doi.org/10.1097/SAP.00000000000000009] [PMID: 26418805]
- [70] Raposio E, Caruana G, Bonomini S, Libondi G. A novel and effective strategy for the isolation of adipose-derived stem cells: Minimally manipulated adipose-derived stem cells for more rapid and safe stem cell therapy. Plast Reconstr Surg 2014; 133(6): 1406-9.
 [PMID: 24867723]
- [71] Scanarotti C, Bassi AM, Catalano M, *et al.* Neurogenic-committed human pre-adipocytes express CYP1A isoforms. Chem Biol Interact 2010; 184(3): 474-83.

 [http://dx.doi.org/10.1016/j.cbi.2010.01.009] [PMID: 20080079]
- [72] Raposio E, Guida C, Baldelli I, et al. Characterization and induction of human pre-adipocytes. Toxicol In Vitro 2007; 21(2): 330-4. [http://dx.doi.org/10.1016/j.tiv.2006.09.022] [PMID: 17113745]
- [73] Coradeghini R, Guida C, Scanarotti C, et al. A comparative study of proliferation and hepatic differentiation of human adipose-derived stem cells. Cells Tissues Organs (Print) 2010; 191(6): 466-77. [http://dx.doi.org/10.1159/000273266] [PMID: 20051678]
- [74] Aluigi MG, Coradeghini R, Guida C, *et al.* Pre-adipocytes commitment to neurogenesis 1: Preliminary localisation of cholinergic molecules. Cell Biol Int 2009; 33(5): 594-601.

 [http://dx.doi.org/10.1016/j.cellbi.2009.02.014] [PMID: 19286468]
- [75] Raposio E, Guida C, Coradeghini R, *et al. In vitro* polydeoxyribonucleotide effects on human pre-adipocytes. Cell Prolif 2008; 41(5): 739-54. [http://dx.doi.org/10.1111/j.1365-2184.2008.00547.x] [PMID: 18673371]
- [76] Caruana G, Bertozzi N, Boschi E, Pio Grieco M, Grignaffini E, Raposio E. Role of adipose-derived stem cells in chronic cutaneous wound healing. Ann Ital Chir 2015; 86(1): 1-4.
 [PMID: 25818696]
- [77] Raposio E, Bonomini S, Calderazzi F. Isolation of autologous adipose tissue-derived mesenchymal stem cells for bone repair. Orthop Traumatol Surg Res 2016; 102(7): 909-12. [http://dx.doi.org/10.1016/j.otsr.2016.07.006] [PMID: 27638160]
- [78] Raposio E, Bertozzi N, Bonomini S, et al. Adipose- derived stem cells added to platelet-rich plasma for chronic skin ulcer therapy. Wounds 2016; 28(4): 126-31.
 [PMID: 27071140]
- [79] Raposio E, Calderazzi F. Fat grafting for chronic heel pain following surgery for adult flatfoot deformity: Pilot study. Foot 2017; 31: 56-60. [http://dx.doi.org/10.1016/j.foot.2017.02.005] [PMID: 28549282]
- [80] Raposio E, Bertozzi N. Isolation of ready-to-use Adipose-derived Stem Cell (ASC) pellet for clinical applications and a comparative overview of alternate methods for ASC isolation. Curr Protoc Stem Cell Biol 2017; 16(41) 1F.17.1-1F.17.
- [81] Simonacci F, Bertozzi N, Grieco MP, Grignaffini E, Raposio E. Procedure, applications, and outcomes of autologous fat grafting. Ann Med Surg (Lond) 2017; 20: 49-60.
 [http://dx.doi.org/10.1016/j.amsu.2017.06.059] [PMID: 28702187]
- [82] Bertozzi N, Simonacci F, Grieco MP, Grignaffini E, Raposio E. The biological and clinical basis for the use of adipose-derived stem cells in the field of wound healing. Ann Med Surg (Lond) 2017; 20: 41-8.
 [http://dx.doi.org/10.1016/j.amsu.2017.06.058] [PMID: 28702186]
- [83] Raposio E, Simonacci F, Perrotta RE. Adipose-derived stem cells: Comparison between two methods of isolation for clinical applications. Ann Med Surg (Lond) 2017; 20: 87-91. [http://dx.doi.org/10.1016/j.amsu.2017.07.018] [PMID: 28736612]
- [84] Simonacci F, Bertozzi N, Raposio E. Off-label use of adipose-derived stem cells. Ann Med Surg (Lond) 2017; 24: 44-51. [http://dx.doi.org/10.1016/j.amsu.2017.10.023] [PMID: 29123656]
- [85] Simonacci F, Grieco MP, Bertozzi N, Raposio E. Autologous fat transplantation for secondary breast reconstruction: Our experience. G Chir 2017; 38(3): 117-23.
 [http://dx.doi.org/10.11138/gchir/2017.38.3.117] [PMID: 29205140]
- [86] Raposio E, Bellini E, Bertozzi N, Simonacci F, Grieco M. Autologous fat transfer in reconstructive breast surgery: Surgical technique. Gazz Med Ital 2018; 177: 97-103.
- [87] Simonacci F, Bertozzi N, Grieco MP, Raposio E. The art and science beyond body contouring a solution for massive weight loss patients. Prensa Med Argent 2018; 104: 2.

 [http://dx.doi.org/10.4172/0032-745X.1000282]
- [88] Gardani M, Bertozzi N, Grieco MP, et al. Breast reconstruction with anatomical implants: A review of indications and techniques based on current literature. Ann Med Surg (Lond) 2017; 21: 96-104.
 [http://dx.doi.org/10.1016/j.amsu.2017.07.047] [PMID: 28794874]
- [89] Polotto S, Grieco MP, Simonacci F, et al. Reduction mammoplasty techniques in post-bariatric patients: Our experience. Acta Biomed 2017; 88(2): 156-60. [PMID: 28845829]

- [90] Grieco MP, Simonacci F, Bertozzi N, Grignaffini E, Raposio E. Breast reduction: A case series analysis. EuroMed Biomed J 2016; 11: 157-64.
- [91] Grieco M, Grignaffini E, Simonacci F, Di Mascio D, Raposio E. Post-bariatric body contouring: Oue experience. Acta Biomed 2016; 87(1): 70-5.
 [PMID: 27163898]

© 2018 Bertozzi et al.

This is an open access article distributed under the terms of the Creative Commons Attribution 4.0 International Public License (CC-BY 4.0), a copy of which is available at: https://creativecommons.org/licenses/by/4.0/legalcode. This license permits unrestricted use, distribution, and reproduction in any medium, provided the original author and source are credited.